

# Tooth Anatomy

Hard · 16 × 16 · 18 words · every direction, backwards too

|   |   |   |   |   |   |   |   |   |   |   |   |   |   |   |   |
|---|---|---|---|---|---|---|---|---|---|---|---|---|---|---|---|
| T | O | E | T | F | U | R | C | A | T | I | O | N | E | E | N |
| E | E | A | S | A | L | I | V | A | R | Y | G | L | A | N | D |
| E | K | W | A | S | M | U | T | N | E | M | E | C | C | H | M |
| E | N | M | A | R | G | I | N | A | L | R | I | D | G | E | I |
| O | C | O | R | A | R | A | I | E | S | C | M | M | M | E | E |
| E | Y | U | B | E | V | R | R | L | O | A | A | U | U | C | E |
| T | I | N | S | R | B | I | O | U | A | P | N | L | N | R | G |
| H | T | A | I | P | A | M | G | L | T | E | D | U | E | O | D |
| F | C | I | N | T | N | L | A | N | H | X | I | G | R | O | E |
| A | K | N | E | W | N | Y | O | H | I | E | B | N | F | T | L |
| A | A | N | P | S | P | E | A | E | C | G | L | I | R | C | A |
| T | S | R | T | E | E | E | D | P | V | P | E | C | A | A | S |
| A | E | T | A | L | A | P | E | N | H | L | L | T | A | N | I |
| S | G | E | R | U | S | S | I | F | N | A | A | U | S | A | C |
| N | L | R | F | H | N | R | L | F | A | H | C | N | P | L | N |
| O | E | I | D | C | D | I | T | O | R | A | P | T | T | B | I |

- ☐ DENTIN
- ☐ CEMENTUM
- ☐ PULP CHAMBER
- ☐ ROOT CANAL
- ☐ APEX
- ☐ ALVEOLAR BONE

- ☐ GINGIVA
- ☐ FURCATION
- ☐ CUSP
- ☐ FISSURE
- ☐ CINGULUM
- ☐ MARGINAL RIDGE

- ☐ INCISAL EDGE
- ☐ PALATE
- ☐ FRENUM
- ☐ SALIVARY GLAND
- ☐ PAROTID
- ☐ MANDIBLE

# Tooth Anatomy: answer key

Hard · 16 × 16 · 18 words · every direction, backwards too



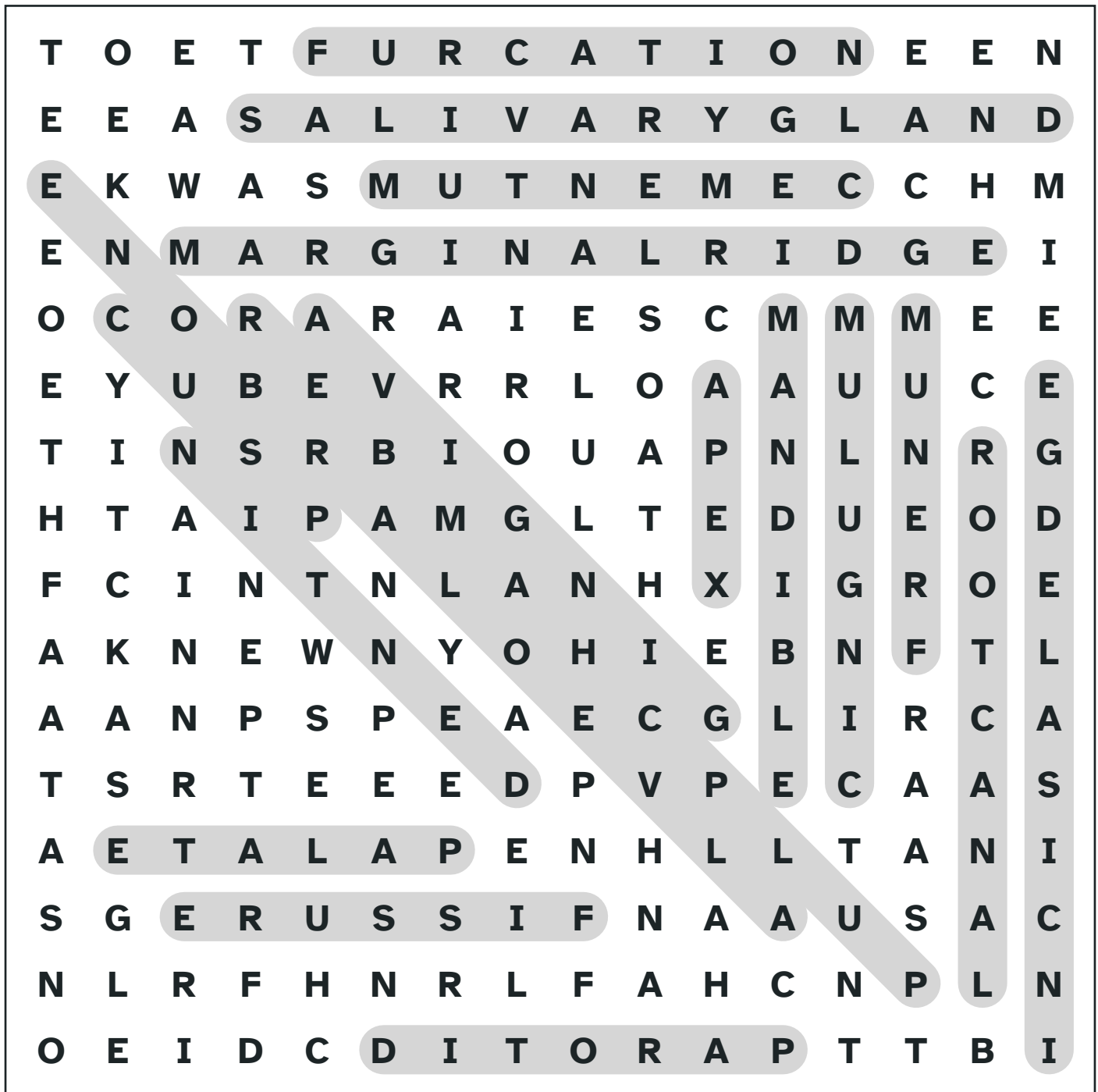

- ☐ DENTIN
- ☐ CEMENTUM
- ☐ PULP CHAMBER
- ☐ ROOT CANAL
- ☐ APEX
- ☐ ALVEOLAR BONE

- ☐ GINGIVA
- ☐ FURCATION
- ☐ CUSP
- ☐ FISSURE
- ☐ CINGULUM
- ☐ MARGINAL RIDGE

- ☐ INCISAL EDGE
- ☐ PALATE
- ☐ FRENUM
- ☐ SALIVARY GLAND
- ☐ PAROTID
- ☐ MANDIBLE